Scintigrafia con leucociti autologhi marcati con ^{99m}Tc -HMPAO: infezione protesica?



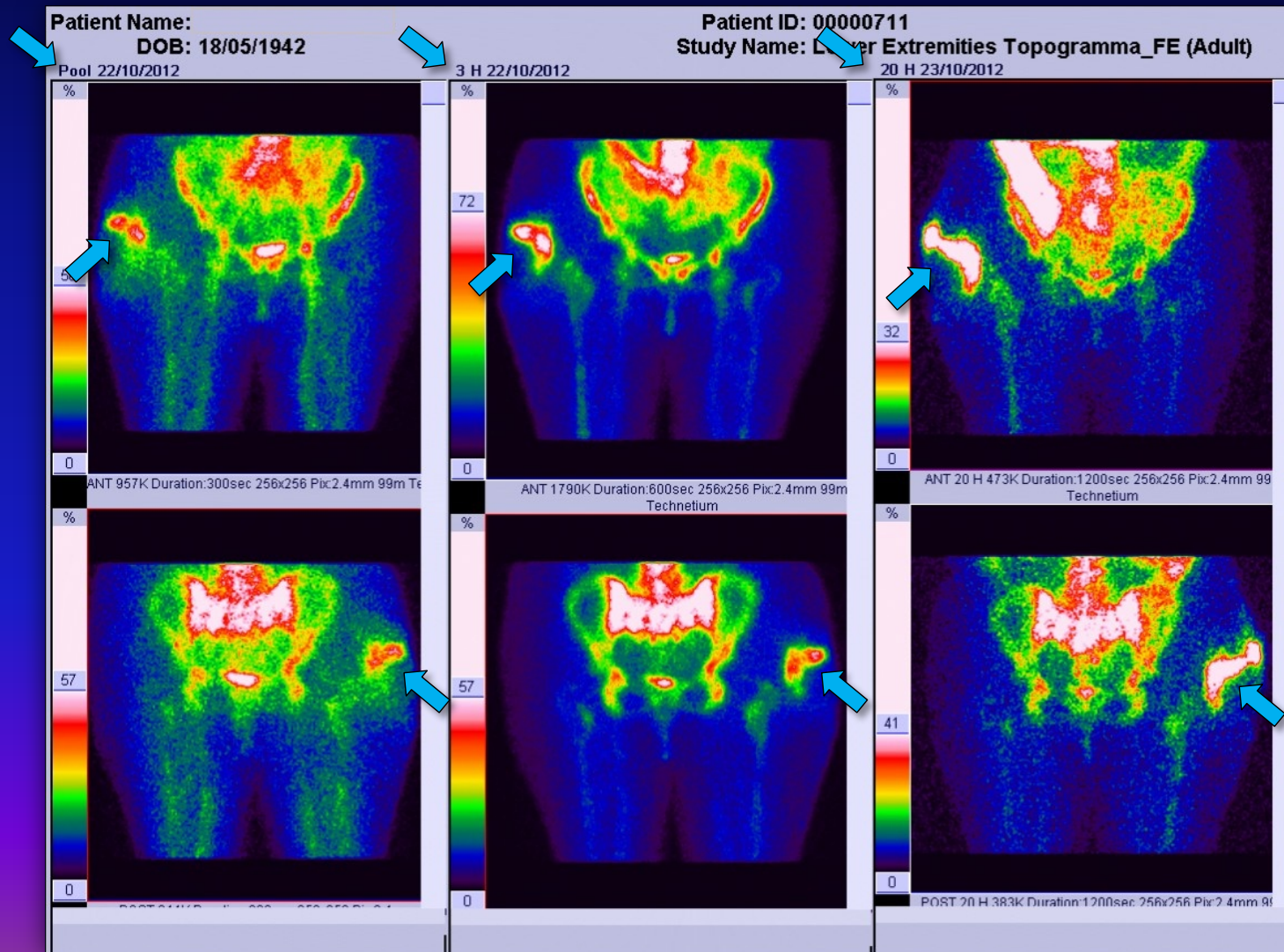

Patient Name:
Study Date: 23/10/2012

Patient ID: 00000711

DOB: 18/05/1942

Study Name: Leukocytes scan

Leucociti marcati [AC_Scatter corrected - AC], 23/10/2012

Coronal

AbdRoutine 2.0 B41s, 23/10/2012

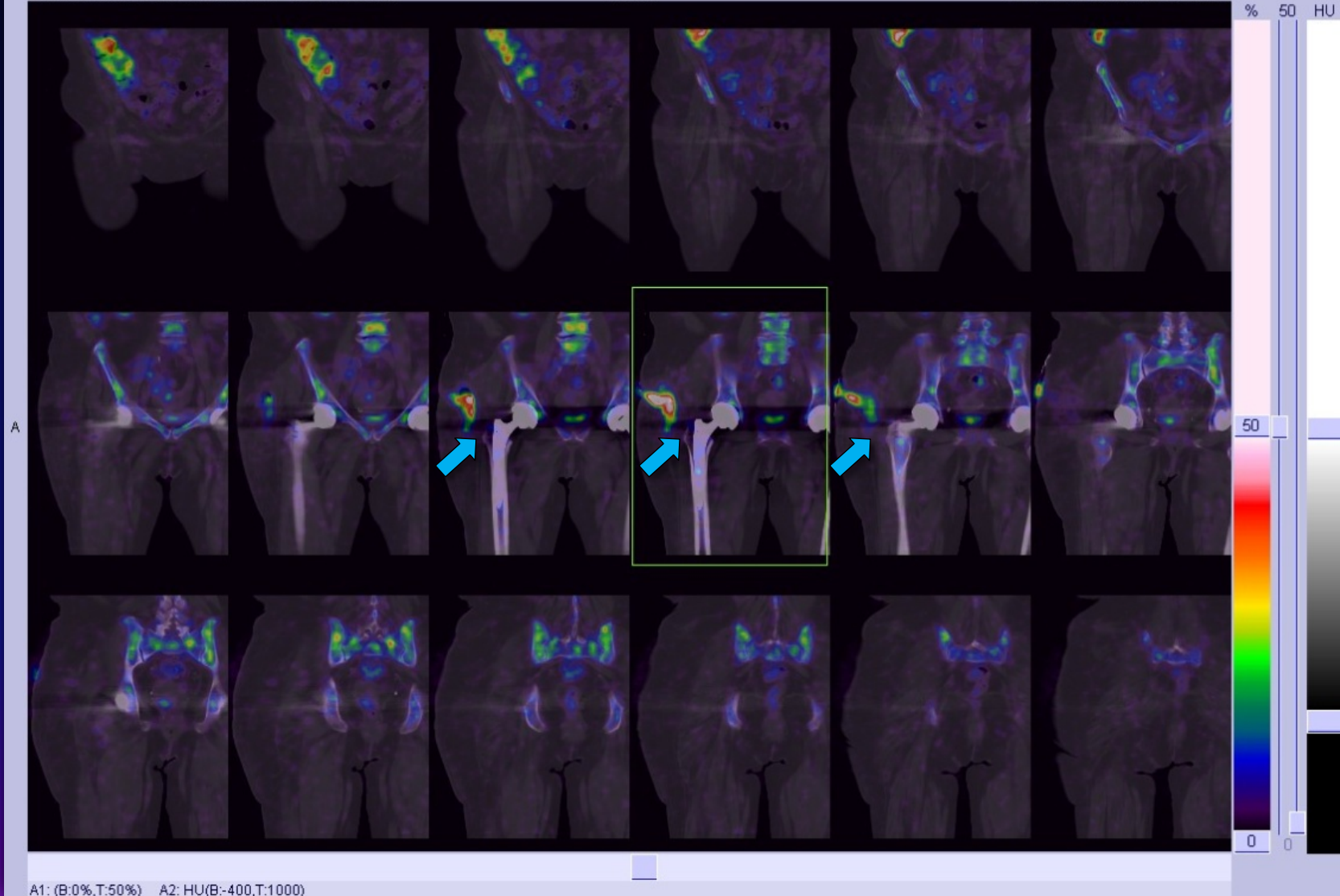

Patient Name:
Study Date: 23/10/2012

Patient ID: 00000711

DOB: 18/05/1942

Study Name: Leukocytes scan



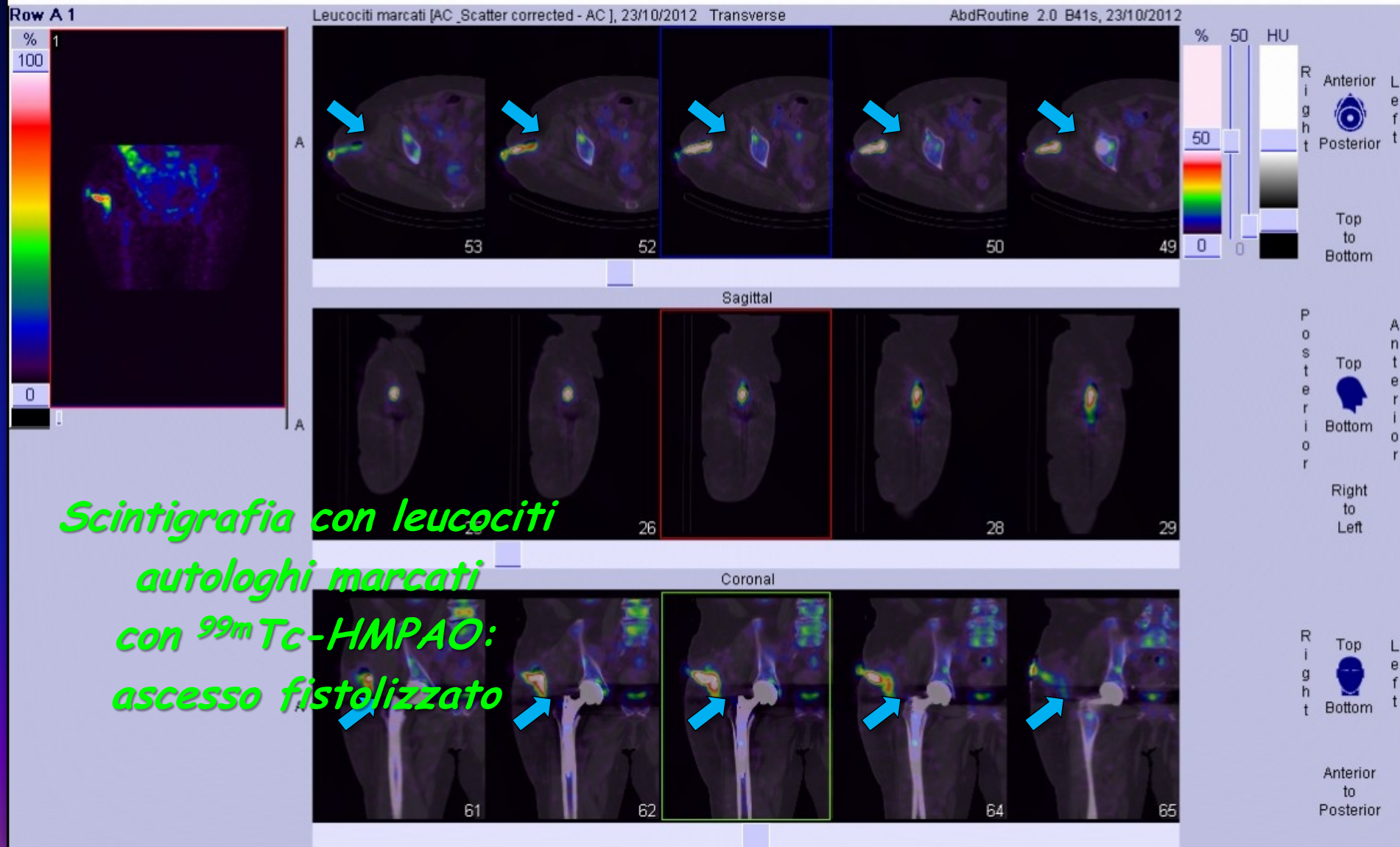

Scintigrafia con leucociti autologhi marcati con ^{99m}Tc -HMPAO



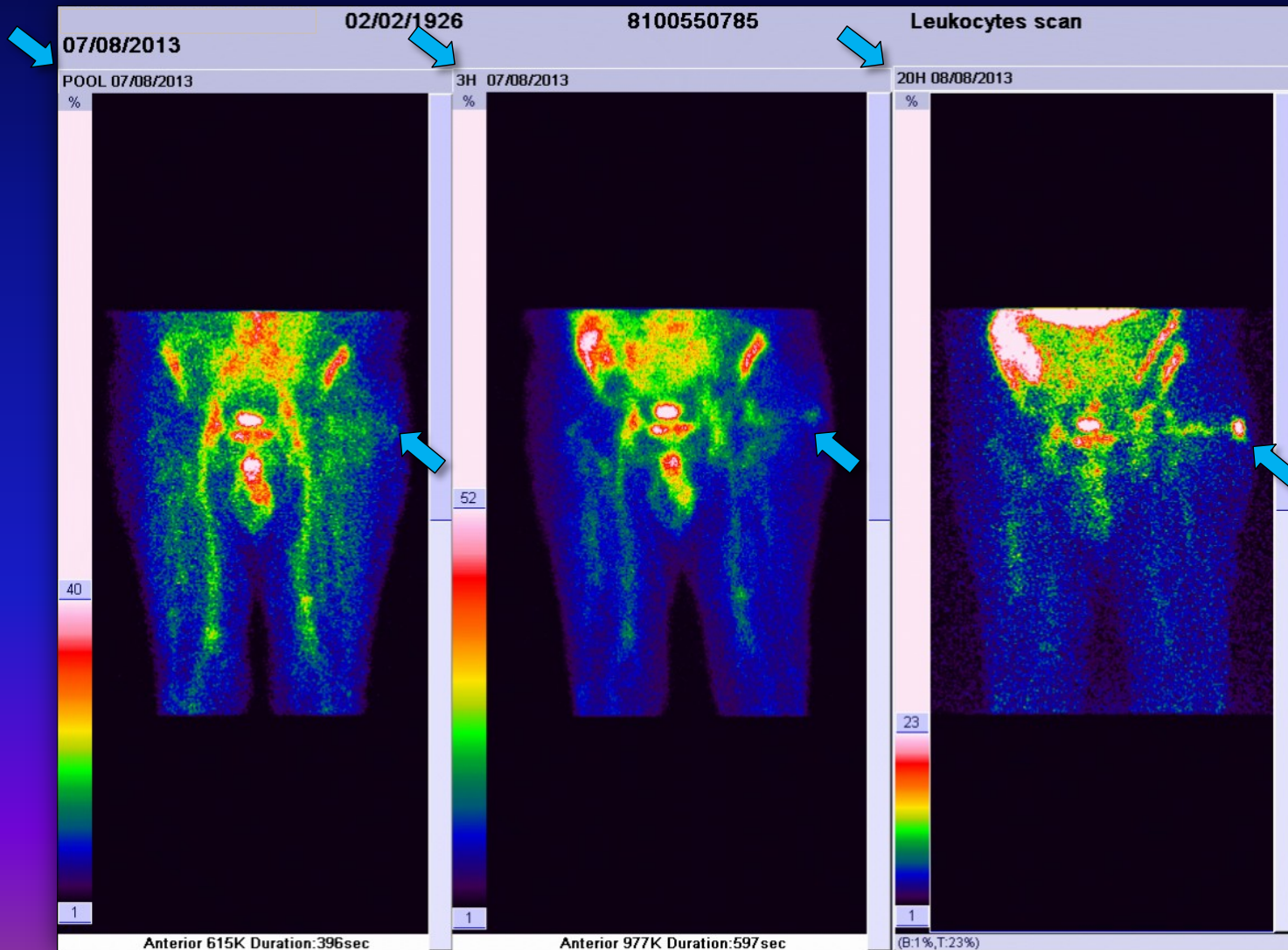

Scintigrafia con leucociti autologhi marcati con ^{99m}Tc -HMPAO: infezione protesica?



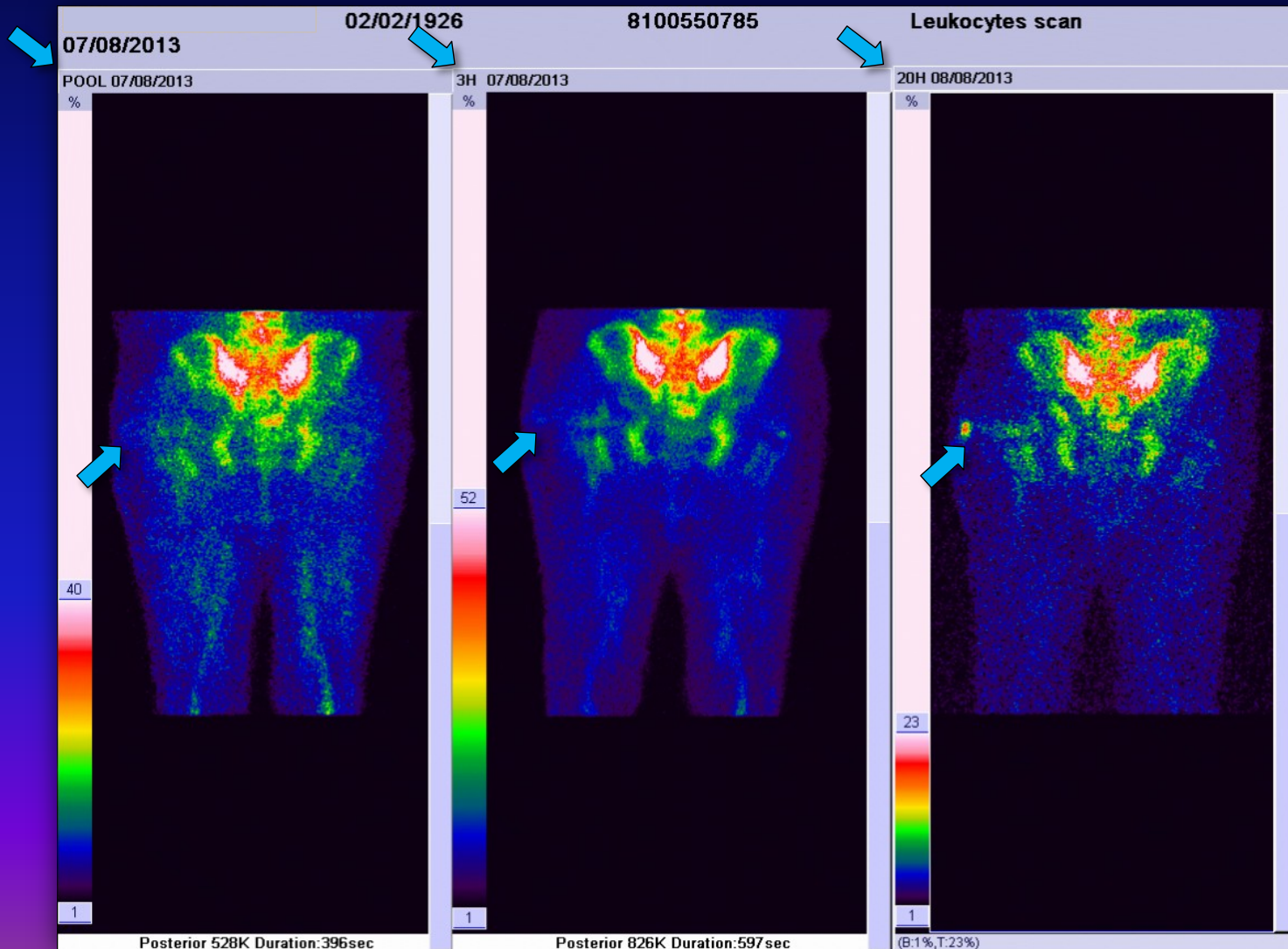

Arcispedale S. Anna - Azienda Ospedaliero-Universitaria di Ferrara
Struttura Complessa di Medicina Nucleare

Patient Name:

Patient ID: 8100550785

DOB: 02/02/1926

Study Name: Tumor Imaging

Study Date: 08/08/2013

Leucociti marcati [AC_Scatter corrected - AC], 08/08/2013

Coronal

AbdRoutine 2.0 B41s, 08/08/2013



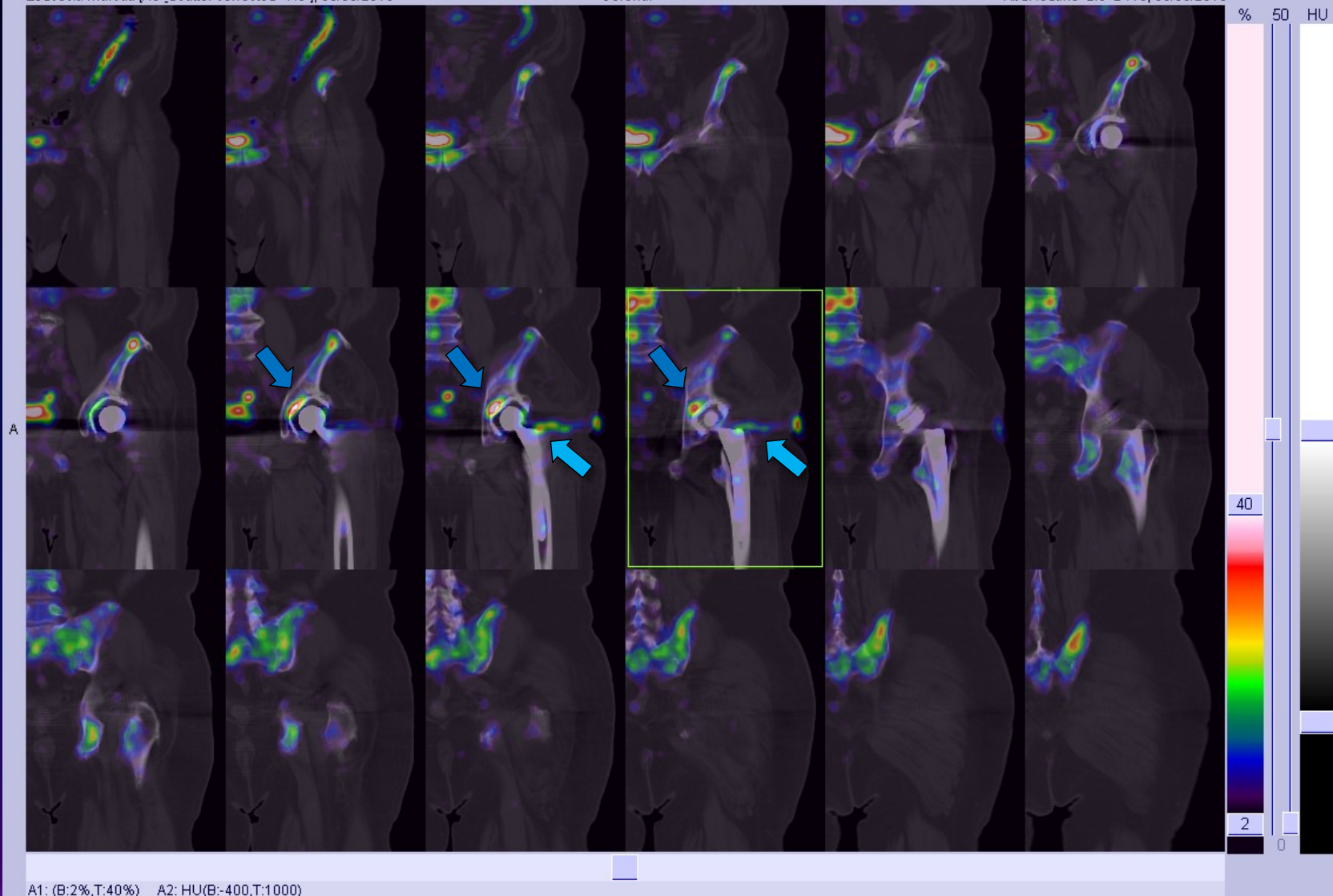

DOB: 02/02/1926

